LIONS
WORLD VISION
INSTITUTE



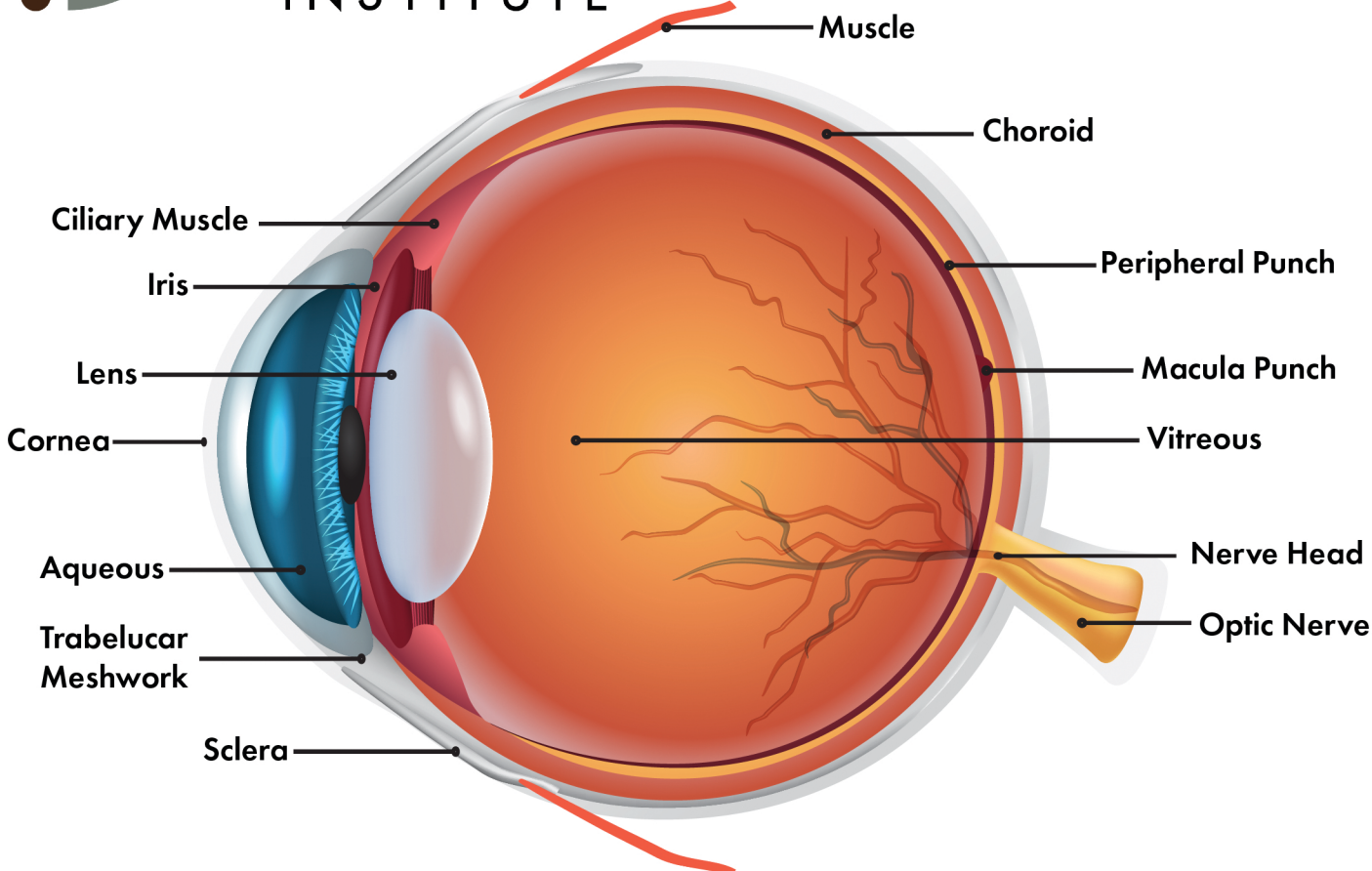

‘LWVI’ DISSECTION

OPTIC NERVE HEAD	TRABELUCAR MESHWORK	MACULAR NEURAL RETINA
EXTERIOR OPTIC NERVE	LIMBAL RING	PERIPHERAL NEURAL RETINA
AQUEOUS HUMOR	CORNEA	NEURAL RETINA
VITREOUS HUMOR	MACULAR PUNCH (RPE-CHOROID)	OPTIC NERVE HEAD
IRIS	PERIPHERAL PUNCH (RPE-CHOROID)	BLOOD PLASMA
CILIARY MUSCLE	PERIPHERAL RPE-CHOROID	WHOLE SERUM
LENS	SCLERA	BLOOD PELLET